

# Wadia Journal of Women and Child Health

Clinical Image

# Granulosa cell tumor

Sunita Sharma<sup>1</sup>, Leena Patwardhan<sup>1</sup>, Dhruv Mamtora<sup>1</sup>

<sup>1</sup>Department of Laboratory, Bai Jerbai Wadia Hospital for Children, Mumbai, Maharashtra, India.

#### \*Corresponding author:

Dr. Leena Patwardhan, Bai Jerbai Wadia Hospital for Children, Mumbai, Maharashtra, India.

#### leenapatwardhan68@gmail.com

Received: 14 June 2022 Accepted: 21 June 2022 Published: 01 July 2022

#### DOI

10.25259/WJWCH\_2022\_15

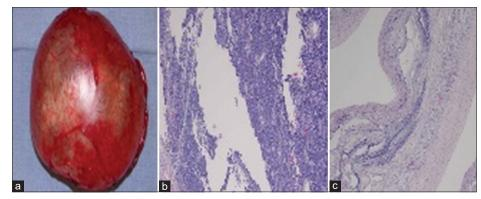

Figure 1: (a) Grossing picture. (b and c) Microscopic picture (Haematoxylin and Eosin staining).

A large benign ovarian cyst [Figure 1] was received in the lab. Grossly, it was a large, spherical, 12 cm in diameter, papery thin cyst filled with dark colored fluid. While further grossing; there was an area of the cyst with a 0.9 cm thick wall. Multiple sections of the same revealed an adult granulosa cell tumor.

In hindsight, if the material was divided or if the sections were not representative of the pathology, the diagnosis would have been missed. Therefore it is of the utmost importance to avoid cutting a resected specimen in the operation theatre<sup>[1]</sup> and submit the entire specimen to a single laboratory. This will aid the correct diagnosis and also save resources as the biopsy material is very precious.

# Declaration of patient consent

Patient's consent not required as patients identity is not disclosed or compromised.

### Financial support and sponsorship

Nil.

### **Conflicts of interest**

There are no conflicts of interest.

## **REFERENCE**

Lee T. Specimen labelling errors: Just don't cut it in the operating room. Dissector 2015;43:23-7.

How to cite this article: Sharma S, Patwardhan L, Mamtora D. Granulosa cell tumor. Wadia J Women Child Health 2022;1(1):42.



This is an open-access article distributed under the terms of the Creative Commons Attribution-Non Commercial-Share Alike 4.0 License, which allows others to remix, transform, and build upon the work non-commercially, as long as the author is credited and the new creations are licensed under the identical terms. @2022 Published by Scientific Scholar on behalf of Wadia Journal of Women and Child Health