

Wadia Journal of Women and Child Health

Clinical Image

Perineal testis: Rare entity with a fascinating history

Arka Banerjee¹, Pradnya S. Bendre¹

¹Department of Pediatric Surgery, Bai Jerbai Wadia Hospital for Children, Mumbai, Maharashtra, India.

*Corresponding author:

Dr. Pradnya S. Bendre, Department of Pediatric Surgery, Bai Jerbai Wadia Hospital for Children, Mumbai, Maharashtra, India.

suhaspradnya@yahoo.com

Received: 14 June 2022 Accepted: 21 June 2022 Published: 01 July 2022

DOI

10.25259/WJWCH_2022_16

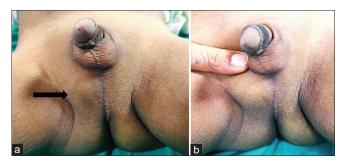

Figure 1: (a) A faint bulge of the right-sided ectopic testis seen in perineum (arrow); (b) Confirmed on palpation.

A true undescended testis (UDT) has halted somewhere along the normal path of descent from the retroperitoneum to scrotum. An ectopic UDT is one that has deviated from that path and can be found in the perineum, femoral canal, penopubic area or even contralateral hemiscrotum (transverse testicular ectopia).[1]

A perineal testis is located in the perineum [Figure 1a] or high on the medial aspect of the thigh lateral to the scrotum. The significance is that, unless specifically looked for, it can easily be missed at clinical examination [Figure 1b] and result in an erroneous conclusion of impalpable or absent testis. Interestingly, the first successful orchidopexy described by Annandale in the British Medical Journal in 1879 was performed on a 3-year-old boy with a perineal ectopic testis. [2] The indication for surgery was to avoid future inconvenience when horse riding!

Declaration of patient consent

The authors certify that they have obtained all appropriate patient consent.

Financial support and sponsorship

Nil.

Conflicts of interest

There are no conflicts of interest.

How to cite this article: Banerjee A, Bendre PS. Perineal testis: Rare entity with a fascinating history. Wadia J Women Child Health 2022;1(1):43-4.



This is an open-access article distributed under the terms of the Creative Commons Attribution-Non Commercial-Share Alike 4.0 License, which allows others to remix, transform, and build upon the work non-commercially, as long as the author is credited and the new creations are licensed under the identical terms. @2022 Published by Scientific Scholar on behalf of Wadia Journal of Women and Child Health

REFERENCES

- 1. Hutson JM. Undescended testis, torsion and varicocele. In: Coran AG, Adzick NS, Krummel TM, Laberge JM, Shamberger RC, Caldamone AA, editors. Pediatric
- Surgery. 7th ed. Philadelphia, PA: Saunders; 2012. p. 1003-19.
- Annandale Y. Case in which a testicle congenitally displaced into the perineum was successfully transferred to the scrotum. Br Med J 1879;1:7-8.