

## Wadia Journal of Women and Child Health

Clinical Image

# Mineralizing angiopathy with basal ganglia stroke

Shirish Balasaheb Deshmukh<sup>1</sup>, Foram Gala<sup>2</sup>

Department of Radiology, KEM Hospital, Department of Radiology, Bai Jerbai Wadia Hospital for Children, Mumbai, Maharashtra, India.

### \*Corresponding author: Shirish Balasaheb Deshmukh, Department of Radiology,

KEM Hospital, Mumbai, Maharashtra, India.

deshmukhshirish21@gmail.com

Received: 24 July 2024 Accepted: 09 August 2024 Published: 23 November 2024

#### DOI

10.25259/WJWCH\_37\_2024

A 1.5-year-old male child presented with difficulty in walking and weakness of the left upper and lower limbs which developed after a minor fall while playing 2 days back, as noticed by the mother. He was referred to our department for magnetic resonance imaging of the brain which revealed acute infarct in the right lentiform nucleus. Magnetic resonance time-of-flight angiography showed no significant abnormality with normal course and caliber of the right middle cerebral artery [Figure 1].

Unenhanced computed tomography (CT) scan of the brain revealed linear calcifications in both the basal ganglia along the lenticulostriate arteries suggesting the diagnosis of mineralizing angiopathy [Figure 2].

Mineralizing angiopathy is a cause of basal ganglia stroke in infants. It has good long-term outcome with standard antithrombotic therapy. Therefore, correct diagnosis by imaging is required to avoid a battery of other investigations for infantile stroke like prothrombotic workup.[1]

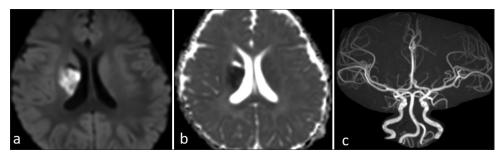

Figure 1: (a) Axial diffusion and (b) apparent diffusion coefficient images show acute infarct in the right lentiform nucleus. (c) Time-of-flight magnetic resonance angiogram shows normal signal in intracranial vasculature with no major vessel occlusion.

How to cite this article: Deshmukh SB, Gala F. Mineralizing angiopathy with basal ganglia stroke. Wadia J Women Child Health. 2024;3:104-5. doi: 10.25259/ WJWCH\_37\_2024



This is an open-access article distributed under the terms of the Creative Commons Attribution-Non Commercial-Share Alike 4.0 License, which allows others to remix, transform, and build upon the work non-commercially, as long as the author is credited and the new creations are licensed under the identical terms. @2024 Published by Scientific Scholar on behalf of Wadia Journal of Women and Child Health

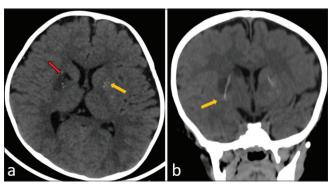

Figure 2: (a) Unenhanced axial and (b) coronal reformatted maximum intensity projection computed tomography images of the brain show linear calcification along the lenticulostriate arteries on both sides (yellow arrows in a and b) and hypodense infarct in the right lentiform nucleus (red arrow in a).

Thin-sliced CT with multiplanar reconstruction is the investigation of choice to pick up the linear calcification of these vessels.

#### Ethical approval

Institutional Review Board approval is not required.

#### Declaration of patient consent

The authors certify that they have obtained all appropriate patient consent.

#### Financial support and sponsorship

Nil.

#### **Conflicts of interest**

There are no conflicts of interest.

#### Use of artificial intelligence (AI)-assisted technology for manuscript preparation

The authors confirm that there was no use of artificial intelligence (AI)-assisted technology for assisting in the writing or editing of the manuscript and no images were manipulated using AI.

#### **REFERENCE**

Baby N, Vinayan KP, Roy AG. Mineralizing angiopathy of lenticulostriate arteries with infantile basal ganglia infarct following minor head trauma: A case series. Ann Indian Acad Neurol 2019;22:316-9.